### ORIGINAL RESEARCH

# Assessment of vitreo- retinal diseases among opthalmic out patients

# <sup>1</sup>Dr Shreyanshi Sharma, <sup>2</sup>Dr SushilOjha

<sup>1</sup>Senior Resident, <sup>2</sup>Associate Professor, Department of Ophthalmology, Government Doon Medical College and Associated Doon Hospital, Dehradun, Uttarakhand, India

## **Correspondence:**

Dr Shreyanshi Sharma

Senior Resident, Department of Ophthalmology, Government Doon Medical College and Associated Doon Hospital, Dehradun, Uttarakhand, India

Email: shreyaanshi76@gmail.com

#### **ABSTRACT**

Background: Retinal diseases are the major causes of visual impairment in developed countries. The present study was conducted to assess vitreo- retinal diseases among opthalmic out patients.

Materials & Methods:84 patients of vitreous retinal diseases of both genders were included.

Best corrected visual acuity (BCVA) at presentation was measured using a Snellen chart. Intraocular pressure was measured by Goldmannapplanation tonometry or an iCare tonometer, and the anterior and posterior segments were examined under slit-lamp biomicroscopy and 90D bio-microscopy. The funduscopic findings were confirmed by binocular indirect ophthalmoscope.

Results: Out of 84, males were 54 and females were 30. Presenting symptoms were floater in 23, poor vision in 15, headache in 11, watering eye in 27, discomfort eye in 32, white eye in 10, traumain 5 and night blindness in 12. The mode of injury was road traffic accident in 26, fall from height in 13, assault/fight in 10, electric wire in 14 and others in 21. Common vitreo- retinal diseases were retinal detachment in 20, hypertensive retinopathy in 16, diabetes retinopathyin 12, retinal vein occlusion in 10, macular hole in 16, optic nerve involvementin 6 and vitreous haemorrhage in 4 cases.

Conclusion: Common vitreo- retinal diseases were retinal detachment, hypertensive retinopathy, diabetes retinopathy, retinal vein occlusion, macular hole, optic nerve involvement and vitreous haemorrhage.

Key words: Diabetes retinopathy, macular hole, vitreo- retinal diseases

## INTRODUCTION

Retinal diseases are the major etiologic factoes of visual impairment in developed countries. Retinal disease had a low priority in prevention of blindness programmes in developing countries mainly because retinal diseases are an uncommon causing factor of blindness in the developing world. In developing countries like India, the primary causes of avoidable blindness are cataract, nutritional blindness, corneal scarring and glaucoma. With various interpolation programmes, the focus has been on the eradication of these conditions such as availability of low- cost technology resulting in snowballing cataract surgical rate, vitamin A distribution and food fortification for corneal scarring from Vitamin A deficiency.<sup>2</sup>

Diabetes mellitus and hypertension are often stated as the underlying diseases for the emergence of retinal diseases.<sup>3</sup> In Asia alone, problems in VR are appraised to increase as

ISSN 2515-8260 Volume 09, Issue 03, 2022

there is an upsurge in the number of people with diabetes mellitus in 2030. The prevalence of hypertension was also increased by 8.3% compared to the previous five years.<sup>4</sup>

Vitreo-retinal disorders create a significant cause of ocular morbidity and vision loss with reported hospital prevalence rates ranging from 4.5% to 13.0%. Previous reports from hospital-based studies and general population to determine causes of low vision have implicated vitreo-retinal diseases as a major public eye health burden. To confront this emerging public health challenge, there is the obvious need to provide affordable and accessible diagnostic and therapeutic facilities, and appropriately trained ophthalmic personnels. The present study was conducted to assess vitreo- retinal diseases among opthalmic out patients.

#### **MATERIALS & METHODS**

The present study comprised of 84patients of vitreous retinal diseases of both genders. The consent was obtained from all enrolled patients.

Data such as name, age, gender etc. was recorded. A careful eye examination was carried out by an expert eye surgeon. Best corrected visual acuity (BCVA) at presentation was measured using a Snellen chart. Intraocular pressure was measured by Goldmannapplanation tonometry or an iCare tonometer, and the anterior and posterior segments were examined under slit-lamp biomicroscopy and 90D bio-microscopy. The funduscopic findings were confirmed by binocular indirect ophthalmoscope. Macular and retinal nerve fibre (RNFL) scans were measured using a Spectral Domain OCT. Hypertensive retinopathy (HTR) was graded using the Keith-Wagener-Barker classification system. Diabetic retinopathy (DR) was classified as per the modified Airlie House or Abbreviated ETDRS classification. Age-related macular degeneration (AMD) was classified by the clinical classification of age-related macular degeneration method. Data thus obtained were subjected to statistical analysis. P value < 0.05 was considered significant.

#### RESULTS

**Table I Distribution of patients** 

Total- 84				
Gender	Males	Females		
Number	54	30		

Table I shows that out of 84, males were 54 and females were 30.

**Table II Presenting symptoms** 

Symptoms	Number	P value
Floater	23	0.05
Poor vision	15	
Headache	11	
Watering eye	27	
Discomfort eye	32	
White eye	10	
Trauma	5	
Night blindness	12	

Table II, graph I shows that presenting symptoms were floater in 23, poor vision in 15, headache in 11, watering eye in 27, discomfort eye in 32, white eye in 10, trauma in  $\frac{5}{100}$  and night blindness in 12. The difference was significant (P< 0.05).

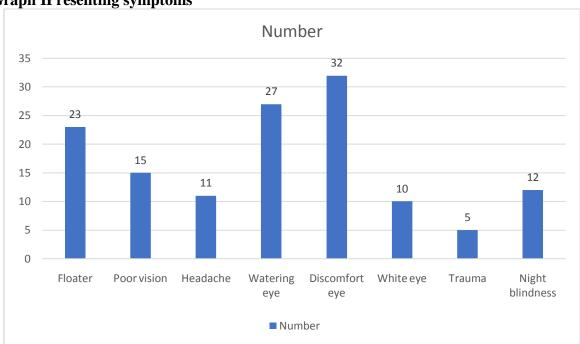

**Graph IPresenting symptoms** 

Table III Mode of injury

Mode of injury	Number	P value
Road traffic accident	26	0.05
Fall from height	13	
Assault/fight	10	
Electric wire	14	
Others	21	

Table III shows that mode of injury was road traffic accident in 26, fall from height in 13, assault/fight in 10, electric wire in 14 and others in 21. The difference was significant (P< 0.05).

Table IV Vitreo- retinal diseases

Vitreo- retinal diseases	Number	P value
Retinal detachment	20	0.05
Hypertensive retinopathy	16	
Diabetes retinopathy	12	
Retinal vein occlusion	10	
Macular hole	16	
Optic nerve involvement	6	
Vitreous haemorrhage	4	

Table IV shows that common vitreo- retinal diseaseswere retinal detachment in 20, hypertensive retinopathy in 16, diabetes retinopathy in 12, retinal vein occlusion in 10, macular hole in 16, optic nerve involvement in 6 and vitreous haemorrhage in 4 cases. The difference was significant (P < 0.05).

#### DISCUSSION

There has been a significant increase in the load of vitreo-retinal disorders globally. With increased longevity and increased uptake of cataract surgical services, retinal diseases especially those due to diabetes and AMD are coming up as important causes of blindness and visual impairment. In spite of the effort and expense involved in acquiring costly equipment and developing skilled human resource for retinal sub specialty, failure in justifying the treatment results of retinal disease has also contributed to the development and strengthening of this assumption. Previous reports from hospital based studies and general population surveys of causes of low vision have implicated vitreo-retinal diseases as the major public eye health burden. The present study was conducted to assess vitreo- retinal diseases among opthalmic out patients.

We found that out of 84, males were 54 and females were 30. Ezeet al<sup>11</sup> determined the rate and pattern of vitreo-retinal diseases at a tertiary eye care center. Diabetic retinopathy (24.9%), hypertensive retinopathy (13.3%), and age-related macular degeneration (10.7%) were the mainvitreo-retinal diseases. Blindness from vitreo-retinal disease was bilateral in 6.1% of subjects and unilateral in 17.5% of subjects. The other frequent co-morbidities were ocular conditions such as refractive error (19.8%), cataract (14.2%), and glaucoma (10.4%); and systemic conditions such as diabetes mellitus (14.6%) and hypertension (13.2%).

We found that presenting symptoms were floater in 23, poor vision in 15, headache in 11, watering eye in 27, discomfort eye in 32, white eye in 10, trauma in 5 and night blindness in 12.Ul Huda et al<sup>12</sup> evaluated the frequency and pattern of retinal diseases in ophthalmic outpatient department of a district hospital. A total number of 173 referred new retina cases were reviewed. Out of 7164 new patients of whom 173 patients were (2.42%) presented with retinal diseases.139 patients were reviewed and followed up. Male: female ratio was 1.24:1. Out of 139 patients 77 (55.4%) were males and 62 (44.6%) females with a peak age group of 41-50 years. Diabeticrelated retinal conditions were 36 cases (25.9%), the most common cause.16 (44.44% of total DR) patients had CSME and 5(14.9%) had ADED. Diabetic retinopathy 36 cases (25.9%), Chorioretinitis 20 cases (14.4%), ARMD 11 cases (7.9%), and Optic atrophy 10 cases (7.2%).

We found that common vitreo- retinal diseases were retinal detachment in 20, hypertensive retinopathy in 16, diabetes retinopathyin 12, retinal vein occlusion in 10, macular hole in 16, optic nerve involvementin 6 and vitreous haemorrhage in 4 cases. Arshantiet al<sup>13</sup> identified pattern and distribution of vitreo-retinal (VR) diseases. Out of 2118 total visits, we found 1191 new cases with VR diagnosis. Male to female ratio was 1.3:1. We found group of 46-65 years are represented in 678 cases (56.9%). Type 2 diabetes mellitus was the most commonly found as a systemic disease (15.5%), followed by the combination of diabetes and hypertension (14%) and hypertension alone (12.9%). History of previous cataract surgery was found in 174 cases (14.6%). Out of 1191 patients, 553 patients (46.4%) were blind. The most common diagnosis was diabetic retinopathy (24.3%), followed by rhegmatogenous retinal detachment (14.2%), and pathological myopia (8.9%). Diabetic retinopathy and pathological myopia affected both eyes in 257 cases (88.6%) and 96 cases (90.6%), respectively, while rhegmatogenous retinal detachment affected one eye in 164 cases (97%). Proliferative diabetic retinopathy was found in 173 cases (59.7%).

Raiet al<sup>14</sup>in their study the 2913 new cases were aged  $47.2 \pm 21.8$  years. 1544 (53.0%) were males. Housewives (953, 32.7%) and farmers (648, 22.2%) were the commonest occupations. Poor vision (41.9%), screening for diabetic and hypertensive retinopathy (13.1%), referral (9.7%), sudden vision loss (9.3%), and trauma (8.0%) were the most common presenting symptoms. Coexistent diabetes and hypertension were the most common associated systemic diseases. Haematological tests (blood sugar, HbA1c and lipid profile, 31.8%), OCT (27.4%), refraction (9.9%), B-scan (8.7%), fundus photography (8.0%) were the most commonly

performed diagnostic tests. Hypertensive retinopathy (18.9%) was the commonest VR disease, followed by refractive errors referred for retinal evaluation (16.7%), diabetic retinopathy with macular oedema (15.8%), and AMD (11.0%). Retinal detachment was more prevalent in females. Rare vision-threatening diseases like seasonal hyper-acute pan-uveitis also presented.

#### **CONCLUSION**

Authors found that common vitreo- retinal diseases were retinal detachment, hypertensive retinopathy, diabetes retinopathy, retinal vein occlusion, macular hole, optic nerve involvementand vitreous haemorrhage.

#### REFERENCES

- 1. Nkanga D et all. Profile, Visual Presentation and Burden of Retinal Diseases Seen in Ophthalmic Clinics in Sub-Saharan Africa. Clinical Ophthalmology. 2020:14 679–687. 12.
- 2. Khan A, Riaz Q, Soomro F, Qidwai U, Qasi U. Frequency and Patterns of Eye Diseases in Retina Clinic of a Tertiary Care Hospital in Karachi. Pak J Ophthalmol 2011; 27(3).
- 3. Hatef E, Fotouhi A, Hashemi H, Mohammad K, Jalali HJ. Prevalence of retinal diseases and their pattern in Tehran: the Tehran eye study. Retina. 2008;28:755–762.
- 4. Thapaet all. Prevalence and pattern of vitreoretinal diseases in Nepal: the Bhaktapur glaucoma study. BMC Ophthalmology 2013: 13:9.
- 5. Thapa et al. Prevalence, pattern and risk factors of retinal vein occlusion in an elderly population in Nepal: the Bhaktapur retina study. BMC Ophthalmology. 2017; 17:162 18.
- 6. Ponto et all. Prevalence and risk factors of retinal vein occlusion: the Gutenberg Health Study. Journal of Thrombosis and Haemostasis. 2015;13(7): 1254–1263.
- 7. Downie LE, Hodgson LAB, D'Sylva C, McIntosh RL, Rogers SL, Connell P, et al. Hypertensive retinopathy: comparing the Keith-Wagener-barker to a simplified classification. J Hypertens. 2013;31(5):960–5.
- 8. Wu L, Fernandez-Loaiza P, Sauma J, Hernandez-Bogantes E, Masis M. Classification of diabetic retinopathy and diabetic macular edema. World J Diabetes. 2013;4(6):290–4.
- 9. Mathew C, Yunirakasiwi A, Sanjay S. Updates in the management of diabetic macular edema. J Diabetes Res. 2015;2015:794036.
- 10. Ferris FL, Wilkinson CP, Bird A, Chakravarthy U, Chew E, Csaky K, et al. Clinical classification of age-related macular degeneration. Ophthalmology. 2013;120(4):844–51.
- 11. Eze BI, Uche JN, Shiweobi JO. The burden and spectrum of vitreo-retinal diseases among ophthalmic outpatients in a resource-deficient tertiary eye care setting in South-eastern Nigeria. Middle East African Journal of Ophthalmology. 2010 Jul;17(3):246.
- 12. ul Huda MM, Khaleque SA, Habibullah M, Farhana Z. Frequency and Patterns of Retinal Eye Diseases in Outpatient Department of a District Hospital in Bangladesh. Medicine Today. 2020 Jan 1;32(1):1-4.
- 13. Arshanti NM, Pantjawati NL, Budiyasa IK, Hartono C. Vitreoretinal diseases in outpatient department of Bali Mandara eye hospital in 2019. International Journal of Retina. 2022 Feb 23;5(1):19-27.
- 14. Rai BB, Morley MG, Bernstein PS, Maddess T. Pattern of vitreo-retinal diseases at the national referral hospital in Bhutan: A retrospective, hospital-based study. BMC ophthalmology. 2020 Dec;20(1):1-1.